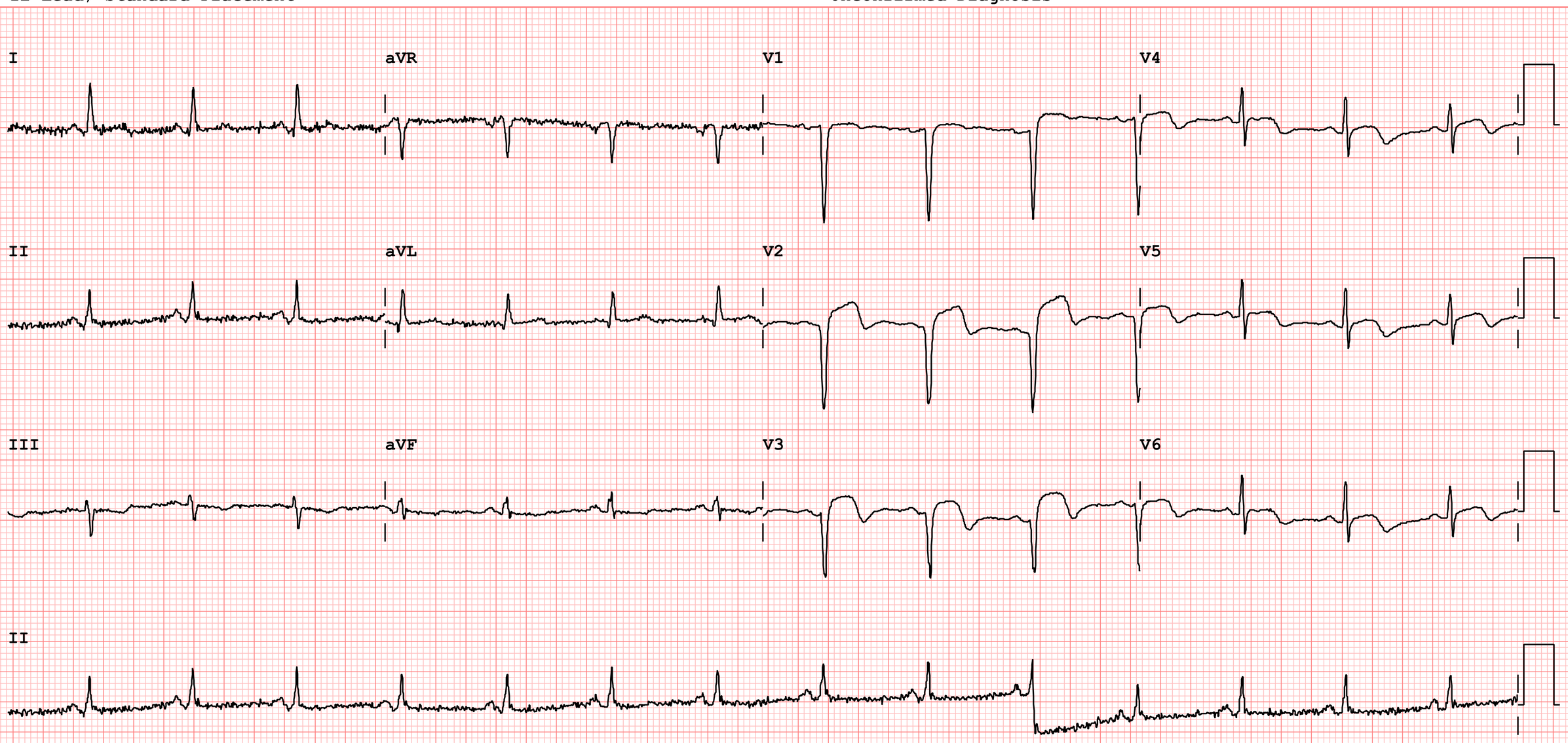
SANA SRINIVAS 29/03/2024 10:47:47

55 Years Male SRINIVASA HEART CENTRE,HNK,WGL.

Rate	87	. SINUS RHYTHM.....normal P axis, V-rate 50- 99
RR	690	. ANTERIOR INFARCT, RECENT.....Q >30mS, ST >0.15mV, T neg, V2-V5
PR	138	. LATERAL LEADS ARE ALSO INVOLVED.....lat Q or ST-T abnormalities
QRSD	79	
QT	382	
QTcB	460	
QTcF	432	
--AXIS--		
P	51	
QRS	21	
T	-31	

- ABNORMAL ECG -

12 Lead; Standard Placement Unconfirmed Diagnosis



Device: Speed: 25 mm/sec Limb: 10 mm/mV Chest: 10.0 mm/mV F 60~ 0.15-150 Hz 100B CL P?